

## Effects of *Androctonus crassicauda* Scorpion Venom on the Heart Tissue

<sup>1</sup>Fatih Bakir, <sup>2</sup>Ozcan Ozkan, <sup>3</sup>Mehmet Eray Alcigir and <sup>3</sup>Sevil Atalay Vural

<sup>1</sup>Biochemistry Department of Numune Hospital, Ankara, Turkey

<sup>2</sup>Refik Saydam Public Health Agency, 06100 Ankara, Turkey

<sup>3</sup>Department of Pathology, Faculty of Veterinary Medicine,  
Ankara University, 06110 Ankara, Turkey

**Abstract:** The aim of this research was to determine the presence of cardiac injury in rabbit animal model with envenomed *Androctonus crassicauda* venom by serial measurements of cardiac troponin I and assessed the histopathologic changes of the heart for evaluation of the extent of damages. Experimental envenomations were performed by intravenous of 0.5 mL of PSS containing a scorpion venom. Blood samples were collected from each animal (0 min [control]) before envenomation. Blood samples were collected from each animal on the 1st, 3rd, 6th and 24th h after venom injection. Serum cardiac troponin I level determined using abbot architect troponin I kit (Abbott Laboratories, USA). Cardiac tissues taken from envenomed animals were for histopathological examination after 24 h. The scorpion venom led to significantly increased in serum cardiac troponin I enzyme activities at the 3rd, 6th and 24th h after injection when compared with those of the control group. *In vivo* effects of the venom observed such as salivation, lacrimation, deep dyspnea and tachypnea in rabbits. Histopathological examination of heart tissue was showed development of myocardial injury. This study demonstrated that *Androctonus crassicauda* venom may be cause development of myocardial injury. The using of cardiac troponin I as a follow-up criterion in the scorpion envenoming may be allow early establishing of the cardiac involvement.

**Key words:** Scorpion, *Androctonus crassicauda*, venom, heart, cardiac troponin I

---

### INTRODUCTION

Scorpions do not harbor agents of disease. However, they are medically important arthropods since, they cause envenomations by stinging humans, most of the time to protect themselves. Several studies on scorpion sting cases emphasized that various clinical pictures are seen ranging local symptoms to serious autonomic and central nervous system symptoms, death due to cardio and respiratory failure, especially in children (Altinkaynak *et al.*, 2002). The clinical symptoms of central and peripheral neurotoxicity, cardiotoxicity and metabolic alterations present in envenomed patients are assumed to be directly related to the concentration of toxins existing in the venom injected by the scorpion (Ozkan *et al.*, 2008).

Scorpion venoms are known to stimulate both branches of the autonomic nervous system simultaneously with predominance of sympathetic stimulation and release of tissue and medullary catecholamines (Cupo *et al.*, 1994; Ismail *et al.*, 1994). Changes in myocyte membrane related to reversibly injury are considered sufficient for the release of cardiac

troponins from the free cytosolic pool whereas in case of irreversible myocardial injury the source of troponin release is the structural damage of myocytes. Myocarditis associated cardiac Troponin I (cTnI) release has been reported with various studies including toxic venom related myocarditis (Meki *et al.*, 1998). Cardiac troponins are highly specific markers of myocardial injury. It has been postulated that unlike other markers of myocardial injury, troponins could be elevated in reversible myocardial injury and the myocardial necrosis does not have to occur for troponins to be release from myocytes. Reversibly, injury related changes in myocyte membrane are considered sufficient for the release of cardiac troponins from the free cytosolic pool whereas in case of irreversible myocardial injury the source of troponin release is the structural damage of the myocytes (Chu *et al.*, 2002; Correa *et al.*, 1997; Ibrahim *et al.*, 1996).

Scorpions as well as human envenomation cases are common in Turkey due to its geographical location, climate and socioeconomic structure (Altinkaynak *et al.*, 2002; Chen *et al.*, 2000). The majority of the envenomation symptoms are due to a massive release of catecholamines which play an important role in the pathogenesis of

scorpion sting. They are released from the adrenal glands and postganglionic nerve endings and increasing the cardiac contractility or causing release of renin from the kidneys. Pulmonary edema as a result of scorpion envenomation is due to myocardial dysfunction (Cupo *et al.*, 1994; Karnad, 1998; Dittrich *et al.*, 2002; Freira-Maria, 1990; Ismail, 1993; Karakurt and Kocak, 2007).

The aim of this research was to determine the presence of cardiac injury in rabbit animal model with envenomed *Androctonus crassicauda* venom by serial measurements of cardiac Troponin I (cTnI). In addition, the role of the scorpion venom assessed the histopathologic changes of the heart for evaluation of the extent of damages.

**MATERIALS AND METHODS**

**Scorpions:** *A. crassicauda* specimens were collected from Southeastern Anatolia region (Sanliurfa), Turkey.

**Experimental animals:** Healthy New Zealand male rabbits (n:6; 2.8-3.0 kg) were used for determination of serum levels of cTnI. They were bred at the Refik Saydam Public Health Agency animal facilities (RSPHA). Rabbits were housed in temperature controlled rooms and received water and food *ad libitum* before being used for study. Throughout the experiment, animals were kept in the experiment room under standard conditions.

**Venom:** Venom was obtained from mature *A. crassicauda* scorpions by electrical stimulation of their telsons. The venom was dissolved with double distilled water and centrifuged at 14000 rpm for 15 min at 4°C. Supernatant was stored at -20°C until use. Supernatant was dissolved in physiologic saline solution (PSS; 0.9% chloride solution) to 2 *A. crassicauda* venoms/mL. Researchers were used for determination of the lethal dose of the scorpion venom was not performed due to determinate *in vivo* effect of single venom.

**Experimental protocol:** Experimental protocols for animal experiments were approved by the ethical committee of the RSPHA. Experimental envenomations were performed by intravenous (i.v.) of 0.5 mL of PSS containing one scorpion venom (*A. crassicauda* scorpion venom). Intravenous administrations were performed into the right ear marginal vein. Blood samples were collected from each animal (0 min control) before envenomation. Blood samples were collected from each animal on the 1st, 3rd, 6th and 24th h after venom injection. Animals were monitored for 24 h. Blood samples were collected from the

left ear central artery. Plasma was collected after centrifugation at 1.500 g for 15 min and aliquots were immediately frozen and used later for biochemical analysis.

**Biochemical analysis:** Serum cTnI level determined using abbot architect troponin I kit (Abbott Laboratories, USA). The architect STAT Troponin-I assay (Abbott Diagnostics) was a 2-step chemiluminescent microparticle immunoassay designed to detect cardiac Troponin I (cTnI) in serum and plasma. Detection limit of cTnI assay was approximately 0.002 ng mL<sup>-1</sup>. Biochemical analyses were carried out at the Biochemistry Department of Ankara Numune Hospital.

**Histological analysis:** The animals were euthanized with cervical dislocation at 24th h after injection venom. For histopathological examination, cardiac tissues taken from envenomed animals were fixed in 10% formalin after macroscopical examination. The tissues were processed routinely and embedded in paraffin. Tissue sections from paraffin blocks were cut at 5 µm and stained with Haematoxylin-Eosin (HE).

**Statistic analysis:** Data analysis performed by Microsoft Excel 2007 (Microsoft Corporation, Seattle, USA) programs. Mean values and SD reported.

**RESULTS AND DISCUSSION**

**Level of cardiac troponin I:** Biomedical marker for myocardial injury was assayed to cardiac dysfunction. The effects of a single i.v. injection *A. crassicauda* venom determined on serum cTnI enzyme activities of rabbits (n:5) at 1st, 3rd, 6th and 24th h after the injection venom (Table 1). As shown Fig. 1, the scorpion venom led to significantly increased in serum cTnI enzyme activities at the 3rd, 6th and 24th h after injection when compared with those of the control group.

**In vivo effect of the experimental envenomation:** The symptoms of envenomation in rabbits were shown in the 1st 20 min after injection. Researchers observed

Table 1: cTnI results

Time (h)	cTnI result					Mean cTnI	SD cTnI
	1st rabbit	2nd rabbit	3rd rabbit	4th rabbit	5th rabbit		
Control	0.01	0.01	0.00	0.01	0.00	0.006	0.01
1	0.00	0.02	0.00	0.02	0.00	0.008	0.01
3	0.03	0.41	0.21	0.09	0.06	0.160	0.16
6	0.07	0.90	0.61	0.18	0.20	0.392	0.35
24	0.06	0.77	0.46	47.38	0.79	9.892	20.96

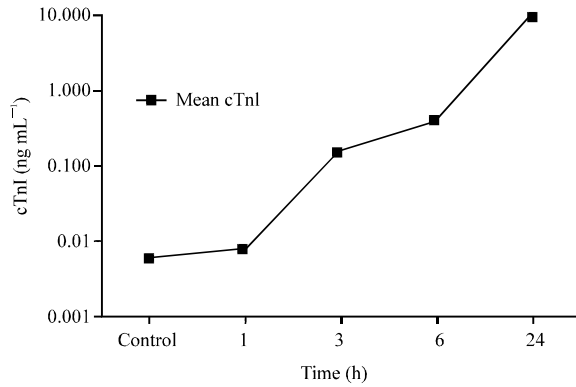

Fig. 1: Serum cTnI enzyme activities in envenomed rabbits. Detection limit of cTnI: 0.002 (ng ML<sup>-1</sup>)



Fig. 2: Hypersalivation showed in all animals after venom injection

hypersalivation (Fig. 2) lacrimation, deep dyspnea and tachypnea in animals. During experiment, a rabbit died after 120 min. However, surviving rabbits after 24 h did not show abnormalities.

**Macroscopical and histopathological findings**

**Macroscopical findings:** Epicardial and all coronary vessels were filled and enlarged with blood related to congestion. When cut according to that from apex to basis of ventricles, septum interventricular and musculus papillaris were seen partially as pale pink colour. In addition, clots were attended in both of ventriculi of the heart.

**Microscopical findings:** Parenchymatous and hydropic degeneration became in almost all cytoplasm of myocytes besides of hyalin degeneration area containing pink

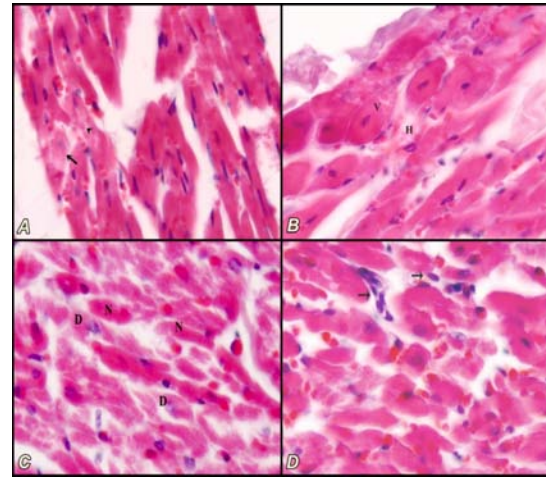

Fig. 3: Histopathological changes of myocardial tissue induced by *Androctonus crassicauda* at 24 h after envenoming. Hematoxylin-eosin, magnification; A) Parenchymatous and hyalin (arrowhead) degeneration in cytoplasm (arrow), HE, x400; B) Vacuoler degeneration in myofibrilles (V) and Haemorrhagie (H), HE, x500; C): Degenerated (D) and Necrotic myofibrilles (N), HE, x400; D): Mononuclear cell infiltration (arrows) and erythrocytes between myofibrilles, HE, x400

granules in cytoplasm of some cardiac myocytes (Fig. 3A). There were many little vacuols which had irregular shape and observed clearly. The picnotic nuclei were also seen with accompanied to vacuoler degeneration in cytoplasm (Fig. 3B). However, necrotic myocytes which had roughly and homogeneously eosinophilic were rarely encountered amongst degenerated myofibrilles. Some myofibrilles were not striatiated completely (Fig. 3C). There were hyperemic capillaries filled by eritrocytes. Moreover, numerous erythrocytes were found at outside of capillaries and among myofibrilles in most areas of myocardium. In addition, mononuclear cells infiltrations, commonly macrophages and rarely lymphocytes were attended, in some areas between myofibrilles as well (Fig. 3D). However, it was not observed any findings in control group.

Important scorpion species threatening public health in Turkey are identified as *Leirurus quinquestriatus*, *A. crassicauda*, *Mesobuthus gibbosus* and *Mesobuthus eupeus* of Buthidae family (Altinkaynak *et al.*, 2002; Cesaretli and Ozkan, 2010; De Roodt *et al.*, 2009; Ucar and Tas, 2003). Scorpion stings are primarily due to accidents and in most cases the scorpion is neither seen nor identified (Magalhaes *et al.*, 1999). In Turkey, Latifi and

Tabataba (1979) reported two cases of children who suffered from myocarditis and pulmonary edema after scorpion stings. Ucar and Tas (2003) reported that two cases (1.17%) resulted in death in 1999. Altinkaynak *et al.* (2002) and Bahloul *et al.* (2004) notified also 8.3% lethality due to cardio and respiratory failure. De-Matos *et al.* (2001) recorded that the patient died due to myocardial ischemia.

In the Middle East, it is known that common scorpion stings were caused by *A. crassicauda*, *L. quinquestriatus* and the remainder were caused by unidentified scorpions (Ismail, 1995). However, scorpions can also control the venom flow so some sting incidents are venomless or only mild envenomations. Therefore, in current research, the animals were experimentally envenomed with venom of extracted from a single *A. crassicauda* scorpion.

Evidence of cardiac injury thus far obtained includes in addition to the clinical manifestations, increased serum level of enzymes CK and its CK-MB fraction, LDH, AST, electrocardiographic changes. A direct effect of scorpion venom on myocardium has been postulated in few studies (Barbouche *et al.*, 1996; Benvenuti *et al.*, 2002; Bertazzi *et al.*, 2003). The presence of cardiac enzymes in the blood serum is usually used diagnosis of tissue injuries. In many studies both in Turkey and other countries, the researchers reported an increase in the levels of LDH, CK, CK-MB and cTnI in patients stung by scorpion and suffering from cardiac lesions (Cupo and Hering, 2002; Cupo *et al.*, 1994; De-Matos *et al.*, 2001; Herrmann *et al.*, 2001; Latifi and Tabataba, 1979; Meki *et al.*, 1998; Pipelzadeh *et al.*, 2006; Sahin *et al.*, 2004). Among biomedical marker for myocardial injury, cardiac troponins are highly specific marker therefore currently considered the gold standard for his diagnosis. Some researchers have also reported that ALT and AST activities in the serum change during scorpion envenomation (Isbister *et al.*, 2003; Omran and Abdel-Rahman, 1992; Osnaya-Romero *et al.*, 2001; Pirgon *et al.*, 2005). Correa *et al.* (1997) and Cupo and Hering (2002) notified that hemorrhage and edema in myocardium were described after injection of sublethal doses of scorpion venom. In the present study, high levels of enzyme cTnI in sera of envenomed animals are most likely a consequence of myocardial damage. The scorpion venom led to significantly increased in serum cTnI enzyme activities at the 3rd, 6th and 24th h after single intravenous (i.v.) injection *A. crassicauda* venom.

In the pathogenesis of scorpion envenomation, number of inflammatory mediators, consisting of prostaglandins, cytokines and nitric oxide besides of complement activation, bradykinin-kallikrein responsible

generally for acute inflammatory reaction (Bawaskar, 2005; Cesaretli and Ozkan, 2010; Demirsoy *et al.*, 2001; Gueron and Ovsyshcher, 1987; Meki *et al.*, 2003; Mirakabadi *et al.*, 2006). As a result of releasing of many mediators, number of pathological changes which include degenerative or necrotic alterations with inflammatory reaction happened at primarily cardiovascular system (Benvenuti *et al.*, 2002; Ismail, 2003) and consecutively in skin and kidney (Pipelzadeh *et al.*, 2007). Freira-Maria (1990), Fukuhara *et al.* (2003), Cupo *et al.* (1994) and Daisley *et al.* (1999) for the pathogenetic mechanism of scorpion envenomation account for releasing of neurotransmitters such as catecholamines and acetylcholine in especially myocardial lesions. There is a fact that toxic and ischemic changes become to result of both directly to cytokine and indirectly to catecholamines (Deshpande and Alex, 2000). Benvenouti *et al.* (2002) and Bertazzi *et al.* (2003) describe to hemorrhage and coagulative myocytolysis and irregular cross band formation in the cytoplasm of cardiomyocytes in *Tityus serrulatus* envenomation. They do not point out direct toxic effect of scorpion toxin into myocardium because not detected any inflammatory reaction or thrombosis or detected only coagulation necrosis in cardiomyocytes. They ascribed this pathologic finding to large amount of catecholamine in circulation. However, Adi-Bessalem *et al.* (2008) considered that prominent interstitial edema, hemorrhage, inflammatory cell infiltration containing leucocytes and fewer macrophages and lymphocytes as a consequences of activated inflammatory reaction. In the our study, it is evaluated as the result of severe acute inflammatory reaction because seen hemorrhage and a few cell infiltration besides of clearly degenerative and necrotic changes. As a result, it is attended in this study, that clinic, pathologic and enzymatic changes at blood due to myocardial injury after *A. crassicauda* envenomation are accounted with releasing of number of inflammatory mediators, cytokines and complement system activation. However, it is thought to be supported with further enzymatic analysis with immunohistopathological methods as for detecting to differ inflammatory mediators and cytokines in cardiac tissues.

## CONCLUSION

This study demonstrated development of myocardial injury in rabbit animal model. Altered cTnI dosage should always be considered a warning sign and the patient should be carefully monitored in terms of cardiorespiratory system. The patient may be prevent from events that will occur later.

REFERENCES

- Adi-Bessalem, S., D. Hammoudi-Triki and F. Laraba-Djebari, 2008. Pathophysiological effects of *Androctonus australis* hector scorpion venom: Tissue damages and inflammatory response. Exp. Toxicol. Pathol., 60: 373-378.
- Altinkaynak, S., V. Ertekin and H. Alp, 2002. Scorpion envenomation in children. Turk. Arch. Ped., 37: 48-54.
- Bahloul, M., C. Ben Hamida, K. Chtourou, H. Ksibi and H. Dammak *et al.*, 2004. Evidence of myocardial ischaemia in severe scorpion envenomation. Myocardial perfusion scintigraphy study. Intensive Care Med., 30: 461-467.
- Bawaskar, H.S., 2005. Management of severe scorpion sting at rural settings: What is the role of scorpion antivenom? J. Venom. Anim. Toxins incl. Trop. Dis., 11: 3-7.
- Benvenuti, L.A., K.V. Douetssa and J.L. Cardoso, 2002. Myocardial necrosis after envenomation by the scorpion *Tityus serrulatus*. Trans. Royal Soc. Trop. Med. Hyg., 96: 275-276.
- Bertazzi, D.T., A.I. de Assis-Pandochi, A.E. Azzolini, V.L. Talhaferro, M. Lazzarini and E.C. Arantes, 2003. Effects of *Tityus serrulatus* scorpion venom and its major toxin, TsTX-1, on the complement system *in vivo*. Toxicon, 41: 501-508.
- Cesaretti, Y. and O. Ozkan, 2010. Scorpion stings in Turkey: Epidemiological and clinical aspects between the years 1995 and 2004. Rev. Inst. Med. Trop. Sao Paulo, 52: 215-220.
- Chen, Y.N., Z.R. Luo, L.J. Zeng, M.Y. Wu, Y.Z. Wu and Z.Y. Lin, 2000. Cardiac troponin I: A marker for post-burn cardiac injury. Ann. Clin. Biochem., 37: 447-451.
- Chu, W.W., R.S. Dieter and C.K. Stone, 2002. Evolving clinical applications of cardiac markers: A review of the literature. WMJ, 101: 49-55.
- Correa, M.M., S.V. Sampaio, R.A. Lopes, L.C. Mancuso, O.A. Cunha, J.J. Franco and J.R. Giglio, 1997. Biochemical and histopathological alterations induced in rats by *Tityus serrulatus* scorpion venom and its major neurotoxin Tityustoxin-I. Toxicon, 35: 1053-1057.
- Cupo, P. and S.E. Hering, 2002. Cardiac troponin I release after severe scorpion envenoming by *Tityus serrulatus*. Toxicon, 40: 823-830.
- Cupo, P., M. Jurca, M.M. Azeedo-Marques, J.S. Oliveira and S.E. Hering, 1994. Severe scorpion envenomation in Brazil, Clinical, laboratory and anatomopathological aspects. Rev. Inst. Med. Trop. Sao Paulo, 36: 67-76.
- Daisley, H., D. Alexander and P. Pitt-Miller, 1999. Acute myocarditis following *Tityus trinitatis* envenoming: Morphological and pathophysiological characteristics. Toxicon, 37: 159-165.
- De Roodt, A.R., N.R. Lago, O.D. Salomon, R.D. Laskowicz and L.E.N. de Roman *et al.*, 2009. A new venomous scorpion responsible for severe envenomation in Argentina: *Tityus confluens*. Toxicon, 53: 1-8.
- De-Matos, I.M., A. Talvani, O.O. Rocha, L. Freire-Maia and M.M. Teixeira, 2001. Evidence for the role of mast cells in the lung edema induced by *Tityus serrulatus* venom in rats. Toxicon, 39: 861-867.
- Demirsoy, A., Y. Durmus and A. Akbulut, 2001. Turkey *Scorpions* (scorpions) and biological investigation of the systematic FAUNA. Project No: 1998 K 1001, 40th General Directorate of the Ministry of Environment Animal Protection, Environmental Protection Department, Ankara.
- Deshpande, S.B. and A.B. Alex, 2000. On the management of scorpion sting/reply letters. Heart, 83: 582-582.
- Dittrich, K., R. Ahmed and A.A. Quanta, 2002. Cardiac arrest following scorpion envenomation, Case reports. Am. Saudi Med., 22: 87-90.
- Freira-Maria, L., 1990. Pharmacology of *Tityus serrulatus* scorpion venom. Anex. Memo. Inst. Butantan, 52: 51-57.
- Fukuhara, Y.D., M.L. Reis, R. Dellalibera-Joviliano, F.Q. Cunha and E.A. Donadi, 2003. Increased levels of IL-1 $\beta$ , IL-6, IL-8, IL-10 and TNF- $\alpha$  in patients moderately or severely envenomed by *Tityus serrulatus* scorpion sting. Toxicon, 41: 49-55.
- Gueron, M. and I. Ovsyshcher, 1987. What is the treatment for the cardiovascular manifestations of scorpion envenomation? Toxicon, 25: 121-124.
- Herrmann, J., L. Volbracht, M. Haude, H. Eggebrecht, N. Malyar, K. Mann and R. Erbel, 2001. Biochemical markers of ischemic and non-ischemic myocardial damage. Med. Klin., 96: 144-156.
- Ibrahim, H.A., Z.I. Nabil and M.S. Abdel-Rahman, 1996. Effect of scorpion *Leiurus quinquestriatus* (H&E) venom on the electrophysiology of mammalian heart. III-Blood biochemical studies. J. Egypt Ger. Soc. Zool., 21: 309-312.
- Isbister, G.K., A. Graudins, J. White and D. Warrell, 2003. Antivenom treatment in Arachnidism. J. Toxicol. Clin. Toxicol., 41: 291-300.
- Ismail, M., 1993. Serotherapy of the scorpion envenoming syndrome is irrationally convicted without trail. Toxicon, 31: 1077-1083.
- Ismail, M., 1995. The scorpion envenoming syndrome. Toxicon, 33: 825-858.

- Ismail, M., 2003. Treatment of the scorpion envenoming syndrome: 12-years experience with serotherapy. *Int. J. Antimicrob. Agents*, 21: 253-261.
- Ismail, M., M.A. Abd-Elsalam and M.S. Al-Ahaidib, 1994. *Androctonus crassicauda* (Olivier), a dangerous and unduly neglected scorpion-I, Pharmacological and clinical studies. *Toxicon*, 32: 1599-1618.
- Karakurt, C. and G. Kocak, 2007. Toxic myocarditis after scorpion envenomation: Case Report. *J. Inonu. Univ. Med. Fac.*, 14: 61-63.
- Karnad, D., 1998. Hemodynamic patterns in patients with scorpion envenomation. *Heart*, 79: 485-489.
- Latifi, M. and M. Tabataba, 1979. Immunological studies on Iranian scorpion venom and antivenom. *Toxicon*, 17: 617-620.
- Magalhaes, M.M., M.E. Preira, C.F. Amaral, N.A. Rezende and D. Campolina *et al.*, 1999. Serum levels of cytokines in patients envenomed by *Tityus serrulatus* scorpion sting. *Toxicon*, 37: 1155-1164.
- Meki, A.R., M.A. Mohey and Z.M. El-Dean, 1998. Serum interleukin-1beta, interleukin-6, nitric oxide and alpha1-antitrypsin in scorpion envenomed children. *Toxicon*, 36: 1851-1859.
- Meki, A.R., Z.M. Mohamed and H.M. Mohey El-deen, 2003. Significance of assessment of serum cardiac troponin I and interleukin-8 in scorpion envenomed children. *Toxicon*, 241: 129-137.
- Mirakabadi, A.Z., A. Jalali, E.A. Jahromi, H. Vatanpour and A. Akbary, 2006. Biochemical changes and manifestation of envenomation produced by *Odonthobuthus doriae* scorpion venom in rabbit. *J. Venom. Anim. Toxins incl. Trop. Dis.*, 12: 67-77.
- Omran, M.A. and M.S. Abdel-Rahman, 1992. Effect of scorpion *Leiurus quinquestriatus* (H&E) venom on the clinical chemistry parameters of the rat. *Toxicol Lett.*, 61: 99-109.
- Osnaya-Romero, N., T.J. Medina-Hernandez, S.S. Flores-Hernandez and G. Leon-Rojas, 2001. Clinical symptoms observed in children envenomed by scorpion stings, at the children's hospital from the state of Morelos, Mexico. *Toxicon*, 39: 781-785.
- Ozkan, O., F. Bakir and S. Adiguzel, 2008. Effects of *Androctonus crassicauda* (Olivier, 1807) (Scorpiones: Buthidae) venom on rat metabolism. *J. Venom. Anim. Toxins incl. Trop. Dis.*, 14: 45-47.
- Pipelzadeh, M.H., A. Jalali, M. Taraz, R. Pourabbas and A. Zaremirakabadi, 2007. An epidemiological and a clinical study on scorpionism by the Iranian scorpion *Hemiscorpius lepturus*. *Toxicon*, 50: 984-992.
- Pipelzadeh, M.H., A.R. Dezfulian, M.T. Jalali and A.K. Mansouri, 2006. In vitro and in vivo studies on some toxic effects of the venom from *Hemiscorpius lepturus* scorpion. *Toxicon*, 48: 93-103.
- Pirgon, O., A. Sert, M.E. Atabek and H. Tokgoz, 2005. The follow-up by cardiac troponin I of cardiac involvement in a case with scorpion envenoming. *Selcuk Tip. Derg.*, 21: 88-90.
- Sahin, A., H. Ozbek, H. Dulger, G. Ozturk and G. Dagoglu, 2004. Effects of scorpion (*Mesobuthus eupeus*) envenomation on blood constituents in rats? *Indian. Vet. J.*, 81: 519-520.
- Ucar, G. and C. Tas, 2003. Cholinesterase inhibitory activities of the scorpion *Mesobuthus gibbosus* (Buthidae) venom peptides. *FABAD J. Pharm. Sci.*, 28: 61-70.